ABA: 71307256

SC

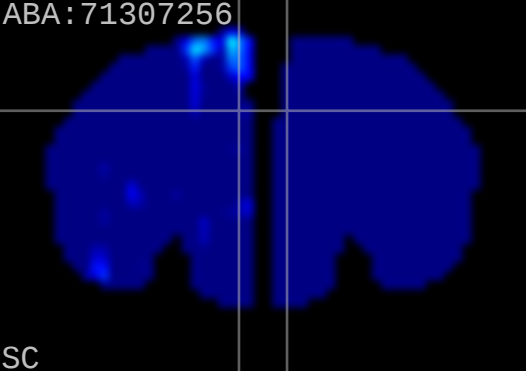

A coronal brain scan image, likely a PET or SPECT scan, showing a cross-section of the brain. The image is divided into four quadrants by a vertical and a horizontal white line. The left hemisphere (viewer's left) shows a blue highlighted region, primarily in the upper left quadrant, with some smaller blue spots in the lower left quadrant. The right hemisphere (viewer's right) is mostly dark, with some faint blue highlights. The text "ABA: 71307256" is in the top left corner, and "SC" is in the bottom left corner.