ABA:71487001

ventral S

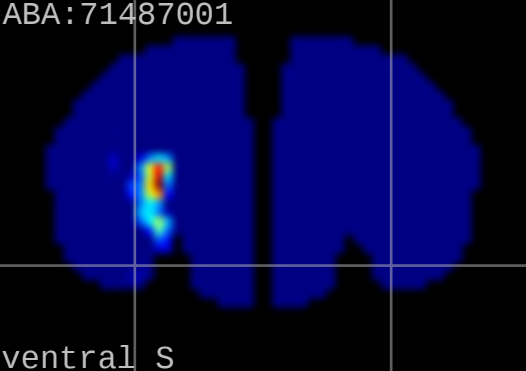

A brain scan image, likely an fMRI or PET scan, showing a cross-section of the brain. The image is predominantly blue, indicating low activity. A small, localized area of high activity is visible in the left hemisphere, colored in red and yellow. This area is labeled 'ventral S' in the bottom left corner. The image is overlaid with a white grid.