ABA: 71489796

Tg



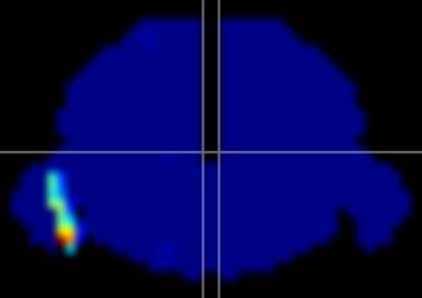

The image displays a brain scan, likely a PET or SPECT scan, showing a localized area of high activity (yellow/red) in the left hemisphere, with the rest of the brain in blue. The image is divided into four quadrants by a white crosshair.