ABA:71668995

LH

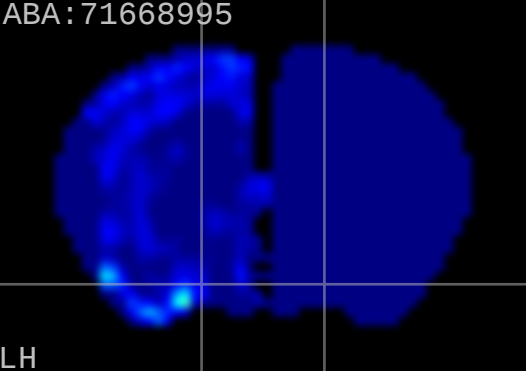

A coronal brain scan image, likely a PET or SPECT scan, showing a blue highlighted region in the left hemisphere. The image is divided into four quadrants by a vertical and a horizontal white line. The text 'ABA:71668995' is in the top left and 'LH' is in the bottom left.