ABA: 71836836

SN



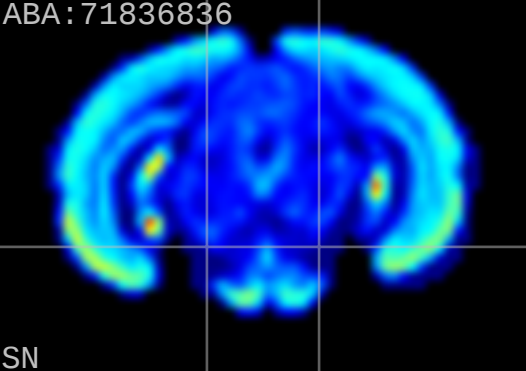

This is an axial PET scan of a human brain. The image shows a cross-section of the brain with a color scale where blue represents low metabolic activity and yellow/red represents high metabolic activity. Two distinct, small, intensely red/yellow spots are visible, one in each temporal lobe, indicating areas of increased glucose metabolism. The rest of the brain tissue shows a more uniform, lower level of activity represented by blue and cyan colors. A white crosshair is centered on the image, with the vertical line passing through the midline and the horizontal line passing through the level of the focal lesions.