ABA:71920431

OB anterior

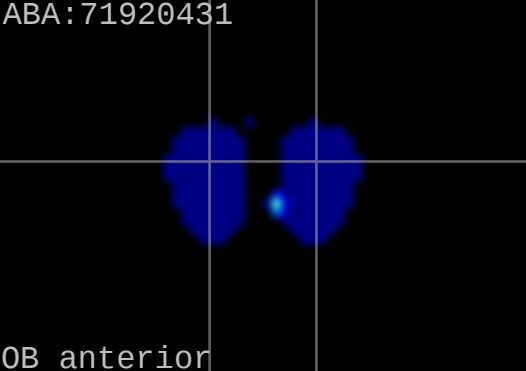

The image displays a brain scan, likely a PET or SPECT scan, showing two distinct blue-colored lobes. A bright, concentrated spot of light blue is visible in the center, between the two lobes. A white crosshair is superimposed on the image, with a vertical line passing through the central spot and a horizontal line passing through the middle of the lobes. The background is black.