ABA:71924363

VMH



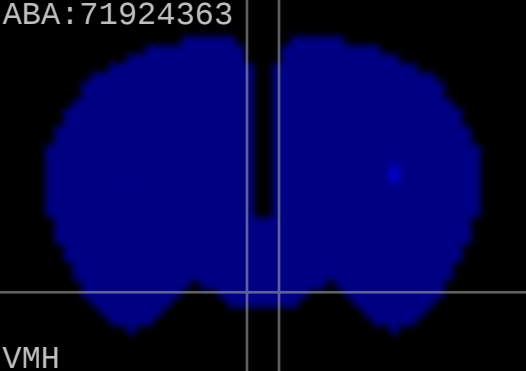

The image shows a coronal section of a brain. A large, irregularly shaped region in the right hemisphere (viewer's left) is highlighted in a solid blue color. This region appears to be within the cerebral cortex and subcortical structures. A small, distinct blue spot is visible in the right hemisphere (viewer's right). The brain is centered on a vertical white line, and a horizontal white line crosses the middle of the image. The background is black.