ABA: 73513582

GP



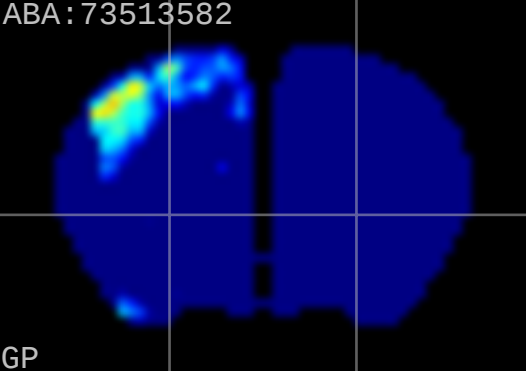

The image displays a brain scan, likely a PET or SPECT scan, showing a localized area of high activity (yellow and red) in the left hemisphere, with the rest of the brain in blue. The image is divided into four quadrants by a white crosshair. The text 'ABA: 73513582' is in the top left, and 'GP' is in the bottom left.