ABA:73521824

CPu medial



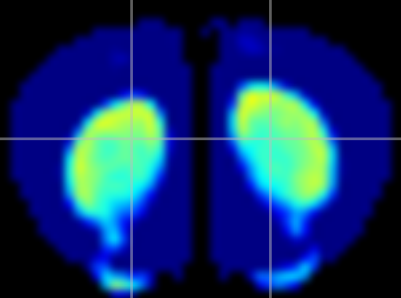

This image is a medial view of a brain scan, likely a PET or SPECT scan, showing two bright yellow/orange regions of high activity in the cerebral hemispheres. The background is blue, indicating lower activity. A white crosshair is centered on the image.