ABA:73769325

VMH

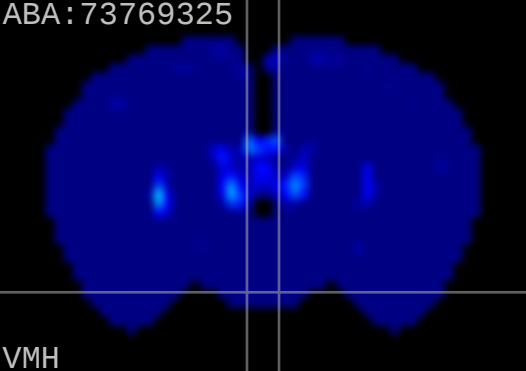

A coronal brain scan image, likely from a rodent, showing a blue highlighted region in the medial prefrontal cortex (VMH). The image is overlaid with a white crosshair. The text 'ABA:73769325' is in the top left and 'VMH' is in the bottom left.