ABA:73817933

VMH



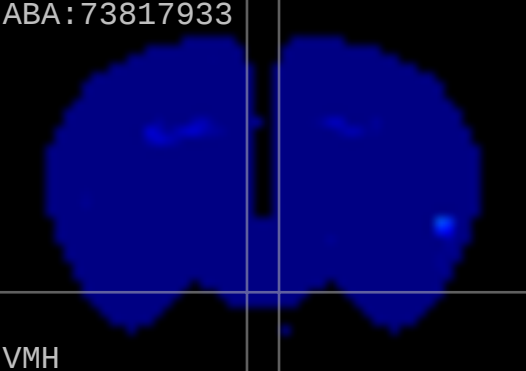

This image is a coronal brain scan, likely an MRI, showing a cross-section of the brain. The image is predominantly blue, with a central vertical line indicating the midline. The text 'ABA:73817933' is located in the top left corner, and 'VMH' is in the bottom left corner. The brain structure is visible as a lighter blue area against a dark background.