ABA:73929593

A anterior

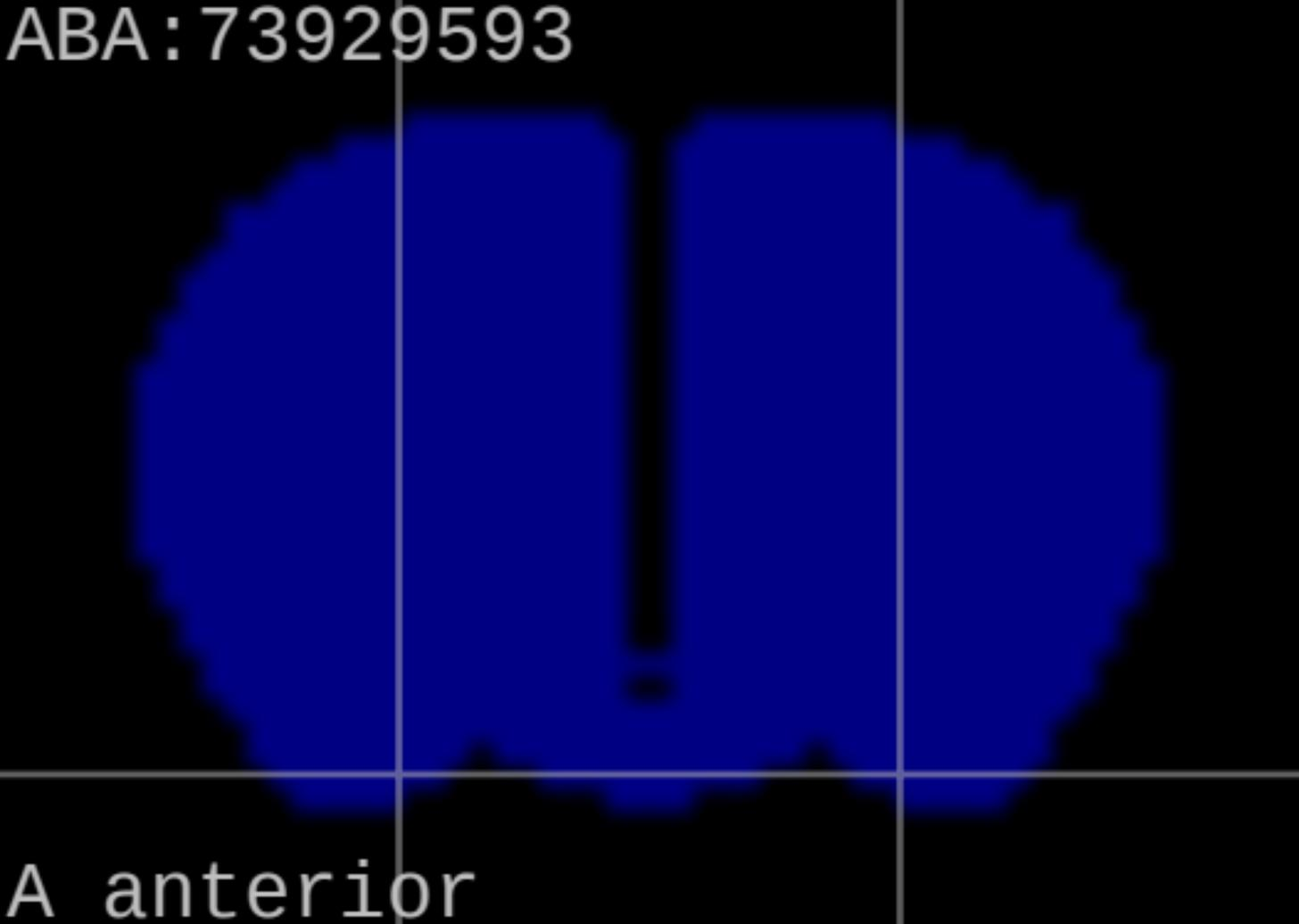

An axial MRI scan of a human brain. A central region, likely the corpus callosum and surrounding white matter, is highlighted in a bright blue color. The rest of the brain tissue is shown in grayscale. A vertical white line is drawn through the center of the brain, and a horizontal white line is drawn across the middle. The text 'ABA:73929593' is in the top left, and 'A anterior' is in the bottom left.