ABA: 74059272

VA/VL



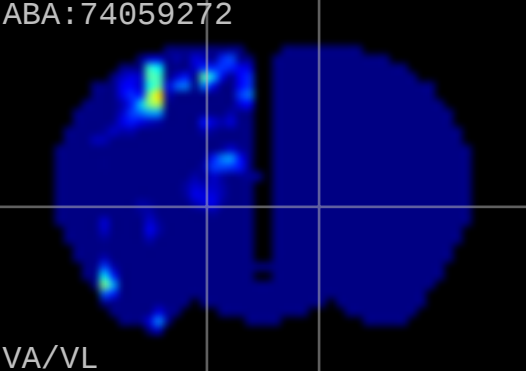

A brain scan image, likely a PET or SPECT scan, showing a cross-section of the brain. The image is predominantly blue, indicating low activity. There are several small, bright yellow and green spots, primarily in the left hemisphere (top left), which indicate areas of increased metabolic or functional activity. A white crosshair is overlaid on the image, with the vertical line passing through the center and the horizontal line passing through the lower part of the brain.