ABA: 74357583

SN



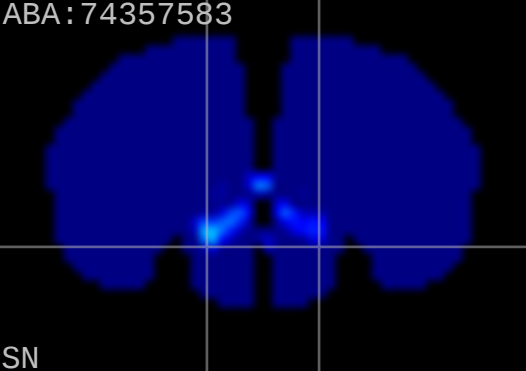

This is an axial PET scan of a human brain. The image shows a cross-section of the brain with a blue highlighted region in the left hemisphere, likely indicating a lesion or area of interest. The image is overlaid with a white grid.