ABA:74431679

A anterior

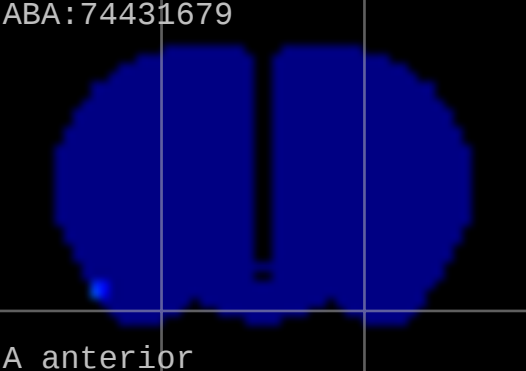

A blue brain scan image, likely a PET or SPECT scan, showing a cross-section of a brain. The image is predominantly blue with some darker areas. A vertical white line and a horizontal white line intersect in the center of the image. The text 'ABA:74431679' is located at the top left, and 'A anterior' is at the bottom left.