ABA:74579422

Cb vermis

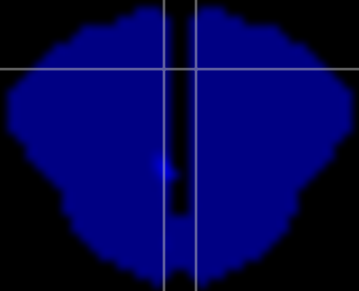

A brain scan image, likely a PET or SPECT scan, showing a coronal cross-section of the brain. The image is predominantly black, with a large, irregularly shaped blue region in the center, representing the cerebellar vermis. A small, bright blue spot is visible within this region, near the midline. The image is overlaid with a white crosshair, consisting of a vertical line and a horizontal line intersecting at the center of the brain.