ABA:74641326

Arc

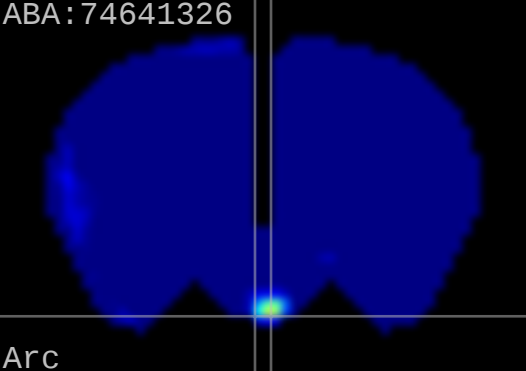

The image displays a brain scan, likely a PET or SPECT scan, showing two large, symmetrical blue lobes. A horizontal white line and a vertical white line intersect at the center of the image. At this intersection point, there is a small, bright yellow-green spot, indicating a region of high activity or concentration. The background is black.