ABA:74658081

VPM/VPL



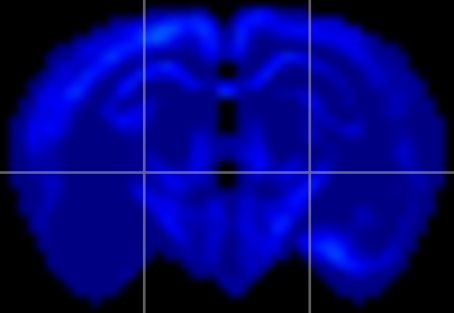

This figure shows an axial brain scan with a blue-colored region of activation. The activation is primarily located in the posterior parietal cortex, specifically in the areas of the Somatosensory Motor Cortex (S1) and the Somatosensory Association Cortex (S2). The activation is bilateral, with a slightly larger area on the left side of the image (patient's right). The image is overlaid with a white grid, and the text 'ABA:74658081' is in the top left and 'VPM/VPL' is in the bottom left.