ABA:74821712

VPM/VPL



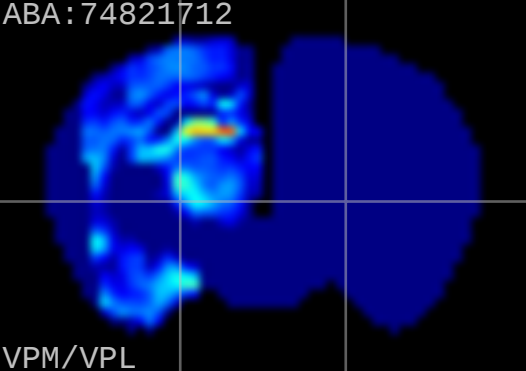

This is a brain scan image, likely an fMRI or PET scan, showing a localized area of high activity (yellow/red) in the VPM/VPL region. The rest of the brain is shown in blue. A crosshair is overlaid on the image.