ABA: 74881744

VPM/VPL

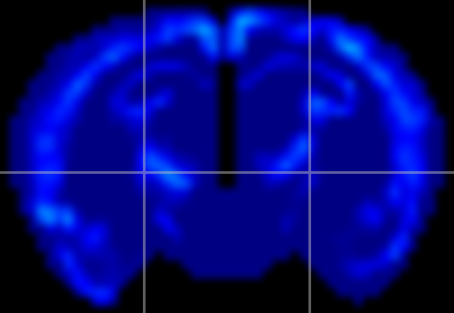

An axial brain scan image showing a blue-colored region of activation. The image is divided into four quadrants by a vertical and a horizontal white line. The blue region is primarily located in the lateral and posterior areas of the brain, consistent with the VPM/VPL (ventral posterior medial/ventral posterior lateral) region. The central sulcus and the midline structures are visible in black.