ABA:75551465

VMH



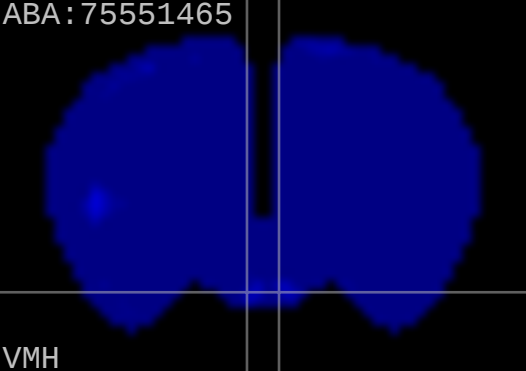

This image shows a coronal section of a brain. A specific region, the ventral medial hypothalamus (VMH), is highlighted in blue. The brain is bisected by a vertical white line, and a horizontal white line crosses the lower portion of the image. The label 'ABA:75551465' is in the top left, and 'VMH' is in the bottom left.