ABA: 75551474

VA/VL

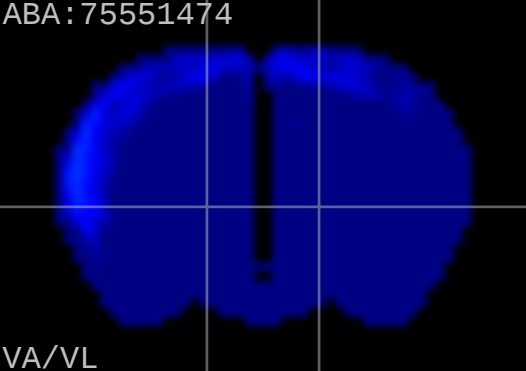

A coronal brain scan image, likely from a PET or SPECT study, showing a blue highlighted region in the left hemisphere. The image is overlaid with a white crosshair. The text "ABA: 75551474" is in the top left, and "VA/VL" is in the bottom left.