ABA:75773701

OB anterior

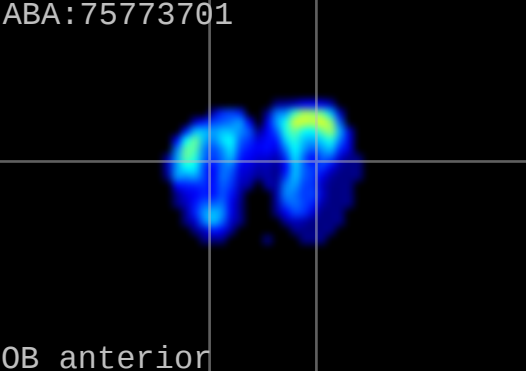

A brain scan image, likely a PET or SPECT scan, showing a cross-section of the brain. The image is centered on a vertical line, with a horizontal line intersecting it. The color scale ranges from blue (low intensity) to yellow (high intensity). The text 'ABA:75773701' is in the top left corner, and 'OB anterior' is in the bottom left corner.