ABA:75934526

S0



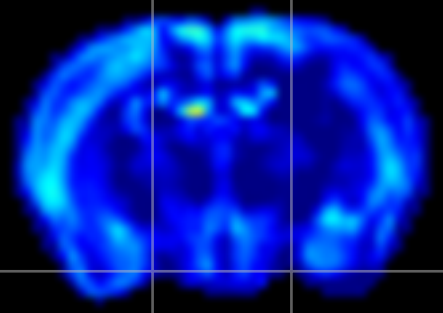

This is an axial PET scan of a human brain. The image shows a cross-section of the brain with various structures visible. A focal area of increased activity, represented by a yellow and red color, is located in the left medial frontal region. The rest of the brain shows a more uniform distribution of activity, represented by blue and green colors. The image is overlaid with a white grid.