ABA:77464962

LH



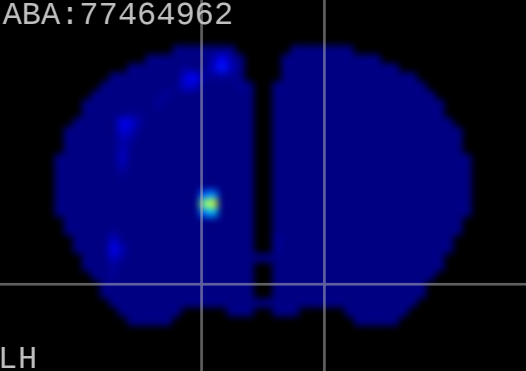

This is a brain scan image, likely an axial slice, showing a localized area of high activity (yellow/green) in the left hemisphere. The rest of the brain is represented in blue. The image is overlaid with a white grid. The text 'ABA:77464962' is in the top left, and 'LH' is in the bottom left.