ABA: 77464962

SC

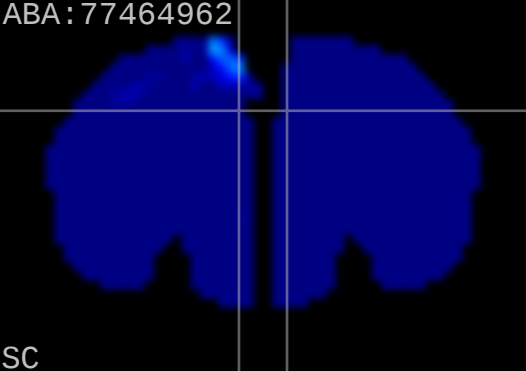

A coronal brain scan image, likely a PET or SPECT scan, showing a cross-section of the brain. The image is predominantly blue, indicating low activity, with a small, bright yellow/orange spot in the upper left quadrant, suggesting a focal area of increased activity. A vertical line and a horizontal line intersect at the center of the brain, dividing it into four quadrants.