ABA:77792631

MD



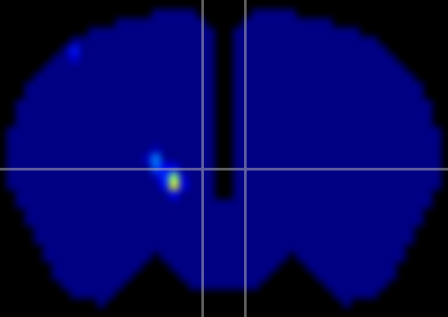

The image displays a cross-sectional view of a brain, likely from a PET or SPECT scan. A blue overlay covers most of the brain tissue, indicating a specific functional region. A prominent yellow-green spot is visible in the lower-left quadrant of the brain, suggesting a localized area of high activity or concentration. The brain is divided into two hemispheres by a vertical line, and a horizontal line crosses the middle. The background is black.