ABA:79588290

Pn

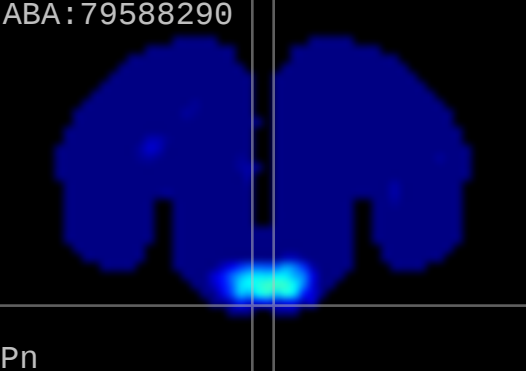

A brain scan image, likely a PET or SPECT scan, showing a cross-section of the brain. The image is predominantly black, with a blue highlighted region in the lower center, indicating a specific area of interest. The blue region is somewhat irregular and has a slightly brighter, yellowish-white center. A vertical white line runs through the center of the image, and a horizontal white line runs across the middle, intersecting at the center of the blue region. The text "ABA:79588290" is visible in the top left corner, and "Pn" is visible in the bottom left corner.