ABA: 79591401

A posterior

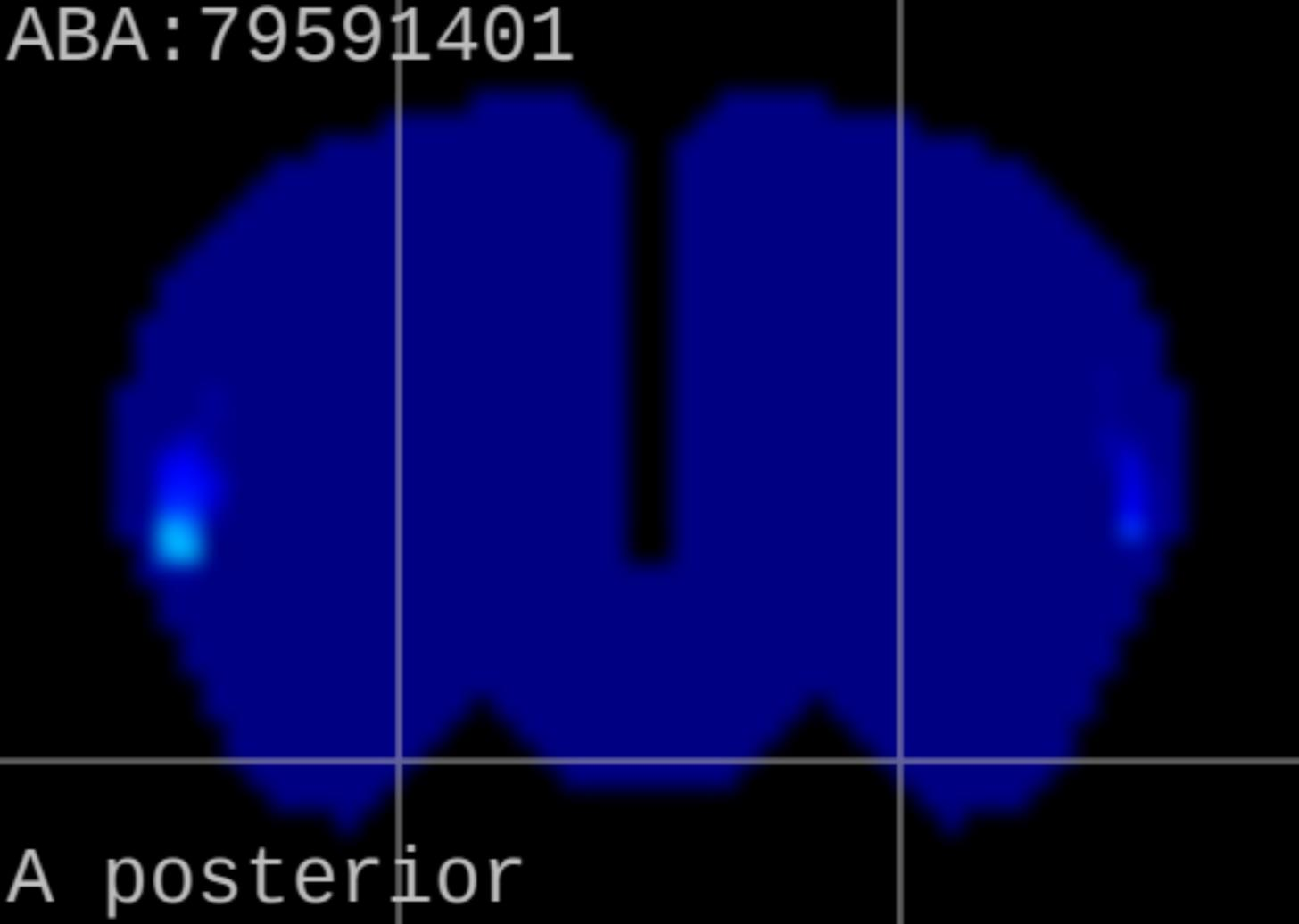

The image displays a cross-sectional scan of a brain, likely an axial slice. The brain tissue is represented by a dark blue color, with a central vertical line indicating the midline. Two distinct, bright blue spots are visible on either side of the midline, in the lateral regions, suggesting areas of high signal intensity or activation. The overall shape of the brain slice is roughly circular with some internal structure visible.