ABA: 79908802

LH

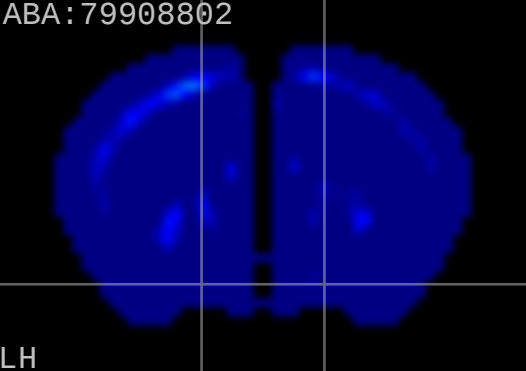

A coronal brain scan image, likely an MRI or PET scan, showing a cross-section of the brain. The image is predominantly black, with a bright blue highlighted region in the left hemisphere (viewer's left). The blue region is roughly oval-shaped and covers a significant portion of the upper and middle sections of the brain. A vertical white line runs down the center of the image, and a horizontal white line runs across the middle, intersecting at the center of the brain. The text 'ABA: 79908802' is located in the top-left corner, and 'LH' is in the bottom-left corner.